

Extensively Drug-Resistant Salmonella typhi Infection: From Pill to Scalpel

Review began 06/04/2022

Review ended 06/09/2022

Published 06/10/2022

© Copyright 2022

Rahim et al. This is an open access article distributed under the terms of the Creative Commons Attribution License CC-BY 4.0., which permits unrestricted use, distribution, and reproduction in any medium, provided the original author and source are credited.

Fawad Rahim ^{1, 2}, Said Amin ^{1, 2}, Mohammad Noor ², Khushal Nadir Hadi ², Sana Aftab ²

1. Internal Medicine, Khyber Girls Medical College, Peshawar, PAK 2. Internal Medicine, Hayatabad Medical Complex Peshawar, Peshawar, PAK

Corresponding author: Said Amin, saidamin@live.com

Abstract

Water-borne infections like typhoid fever are common in the developing world. The emergence of extensively drug-resistant Salmonella typhi (XDR S. typhi) is of great concern for both local and global public health. Fever, diarrhea, and abdominal pain are the commonest manifestations of typhoid fever. Abdominal pain may be due to ileal and colonic inflammation/ulceration and mesenteric lymphadenitis. Sometimes, abdominal pain in typhoid is due to ileal perforation leading to peritonitis, and acute appendicitis which needs urgent surgical intervention. Delayed surgical intervention can result in morbidity and sometimes even death.

We report a case of XDR S. typhi infection in a 17-year-old female who presented with fever and abdominal pain. During the course of the hospital stay, while she was on appropriate antibiotics, her abdominal pain worsened due to acute appendicitis. She underwent an appendectomy and had an uneventful recovery. This is the first case, to our knowledge, of acute appendicitis caused by XDR S. typhi.

Although appropriate antibiotics are the mainstay of treatment for typhoid fever, physicians should be mindful that surgical consultation may be necessary in certain cases.

Categories: Internal Medicine, General Surgery, Infectious Disease

Keywords: abdominal pain, appendectomy, acute abdomen, appendicitis, extensively drug resistant typhoid, extensively drug resistant (xdr), salmonella enterica serovar typhi

Introduction

In developing countries, where there is a lack of proper sewage disposal and clean drinking water, waterborne illnesses like cholera, typhoid fever, and viral hepatitis are still significant public health concerns [1]. Globally, up to 20 million people get infected with Salmonella typhi (S. typhi), resulting in 128,000 to 160,000 deaths every year [2].

Fever, abdominal pain, and diarrhea are the most common manifestations of typhoid fever. Abdominal pain in typhoid fever is multifactorial. It may be due to inflamed ileum, perforation of ileum leading to peritonitis, ileocolonic inflammation, mesenteric lymphadenitis, or acute appendicitis. Rarely, typhoid fever is complicated by gastrointestinal bleeding, visceral abscesses, vertebral abscess, osteomyelitis, and encephalopathy [3].

Acute appendicitis is a common surgical emergency, but it is rare to get acute appendicitis due to S. typhi. Cases of acute appendicitis due to drug-sensitive S. typhi in children and adults have been reported in the past [4-5]. With its emergence in 2018 in Hyderabad, Pakistan, 14,360 cases of extensively drug-resistant Salmonella typhi (XDR S. typhi) have been reported by the National Institute of Health (NIH), Pakistan [6]. The outbreak is not only a local health issue but cases of XDR S. typhi have been reported in the United States of America (USA), the United Kingdom, and Canada among travelers from Pakistan [7]. Nine cases of XDR S. typhi have been reported in the USA among those who did not travel outside the USA [8]. The outbreak is threatening global health as an XDR S. typhi strain resistant to azithromycin has already been reported in Bangladesh [9].

Acute hepatitis, visceral abscesses in organs like the spleen and splenic and renal infarcts have been reported in association with XDR S. typhi [10-11]. During the course of our literature search, this is the first case report of acute appendicitis caused by XDR S. typhi.

Case Presentation

A 17-year-old girl presented to the emergency room of Hayatabad Medical Complex, Peshawar, Pakistan, with complaints of fever, loose stools, and abdominal pain for eight days. The fever was continuous, high-grade, spiking up to 104 °F. She also had watery diarrhea, about eight episodes per day, associated with abdominal pain. The pain was dull in nature, localized to the epigastrium and the right hypochondrium,

How to cite this article

Rahim F, Amin S, Noor M, et al. (June 10, 2022) Extensively Drug-Resistant Salmonella typhi Infection: From Pill to Scalpel. Cureus 14(6): e25840. DOI 10.7759/cureus.25840

with radiation to the right flank and right iliac fossa. She was diagnosed as having type 1 diabetes mellitus three years ago. She was on a basal-bolus insulin regimen with variable glycemic control. She used to take meals from nearby restaurants where food hygiene was substandard. None of her family members had similar symptoms.

On physical examination, she had a temperature of 102 °F, blood pressure of 100/60 mmHg, pulse of 105 beats per minute, and oxygen saturation of 98% on room air. She was tender in the right upper abdomen and bowel sounds were present. The rest of the physical examination was unremarkable.

She was admitted to the medical unit for a workup. Food poisoning, enteric fever, amebiasis, acute viral hepatitis, and shigellosis were considered in the differential diagnosis. Blood culture, stool routine examination, and ultrasound of abdomen and pelvis were requested in addition to routine investigations. She was started on meropenem as empiric treatment for enteric fever and fluid replacement. The investigations are summarized in Table [1](#).

Investigations	Reference range	Results
Hemoglobin (g/dL)	13.5 – 17.5	10.4
Platelet count ($\times 10^3/\text{mCL}$)	150 – 450	220
White cell count ($\times 10^3/\text{mCL}$)	4.5 – 11	6.42
Neutrophils (%)	40 – 60%	64
Lymphocytes (%)	20 – 40%	33
Monocytes (%)	2 – 8%	03
Eosinophils (%)	1 – 4%	00
C-Reactive Protein (mg/dL)	< 0.5	33.5
Total Bilirubin (mg/dL)	0.2 – 1.2	0.5
Alanine Aminotransferase (IU/L)	< 45	82
Alkaline Phosphatase (IU/L)	< 350	333
Serum Albumin (g/dL)	3.4 – 5.5	3.5
Serum Creatinine (mg/dL)	0.5 – 1.2	0.5
Urea (mg/dL)	20 – 40	13
PT (seconds)	12	12
APTT (seconds)	28	35
HBsAg (ELISA)	Non-reactive	
Anti-HCV (ELISA)	Non-reactive	
Anti-HIV (ELISA)	Non-reactive	
Dengue NS-1 antigen	Non-reactive	
Dengue IgM Antibodies	Non-reactive	
SARS-CoV-2 PCR	Not detected	
Malarial Parasite	Not seen	
Stool Analysis	Within normal limits	
Urine Analysis	Within normal limits	
Ultrasound of Abdomen and Pelvis	Few mesenteric lymph nodes, the largest measuring up to 8 mm	

TABLE 1: Investigations at the time of admission

g/dl: Gram per deciliter, mCL: Microliter, mg/dL: Milligram per deciliter, PT: Prothrombin time, APTT: Activated partial thromboplastin Time, IU/L: International unit per liter, g/dL: Gram per deciliter, ELISA: Enzyme-linked immunosorbent assay, HBsAg: Hepatitis B surface antigen, HCV: Hepatitis C virus, HIV: Human immunodeficiency virus, PCR: Polymerase chain reaction, NS: Non-structural protein, SARS-CoV-2: Severe acute respiratory syndrome coronavirus 2, IgM: Immunoglobulin M, IgG: Immunoglobulin G

On day three of her admission, the abdominal pain increased in intensity, with severe tenderness in the right iliac fossa and right flank region. The surgical team advised contrast-enhanced computed tomography of the abdomen and pelvis. It revealed signs of a thick-walled appendix with free intraperitoneal fluid and mesenteric lymphadenopathy suggestive of acute appendicitis without definite evidence of perforation (Figure 1).

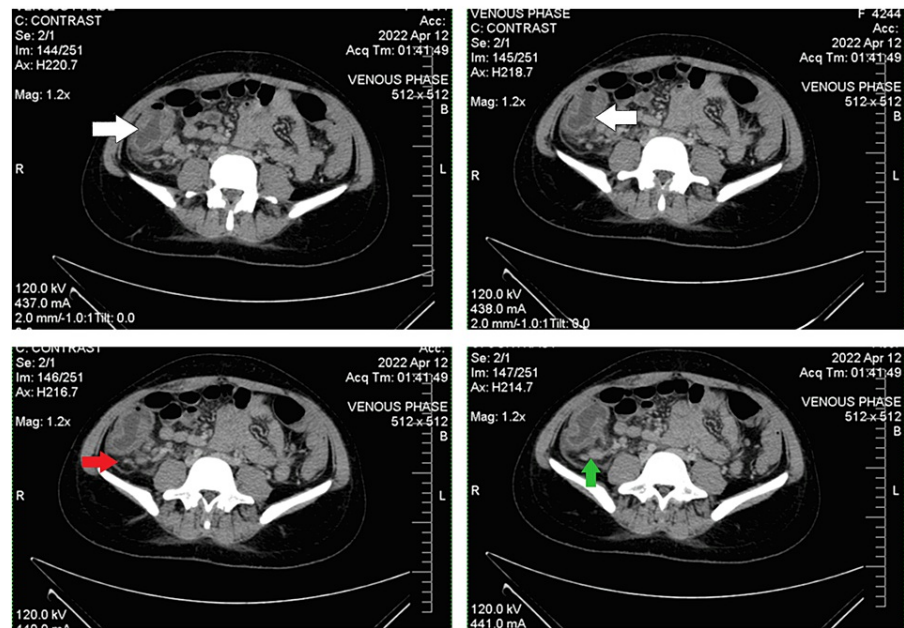

FIGURE 1: Contrast-enhanced computed tomography of the abdomen and pelvis showing thick-walled, inflamed appendix and cecum (white arrows), surrounding fat stranding (red arrow), and mesenteric lymphadenopathy (green arrow)

She underwent an emergent appendectomy. During surgery, 300 ml of reactive straw-colored fluid was drained, and a phlegmonous appendix was excised and sent for histopathological analysis. Meanwhile, the preliminary report of her blood culture suggested the growth of gram-negative rods, which was highly suggestive of *S. typhi*. She became pain-free after the surgery, but the fever persisted for the next two days. The final report of her blood culture demonstrated growth of XDR *S. typhi* sensitive only to imipenem, meropenem, and azithromycin, while resistant to ampicillin, fluoroquinolones, ceftriaxone, cefixime, co-trimoxazole, and chloramphenicol. She remained pain-free and afebrile and was discharged on the seventh postoperative day. She received meropenem for a further one week as an outpatient. She was asymptomatic during a follow-up visit in the outpatient department two weeks after discharge. The histopathology report was suggestive of acute appendicitis (Figures 2-4).

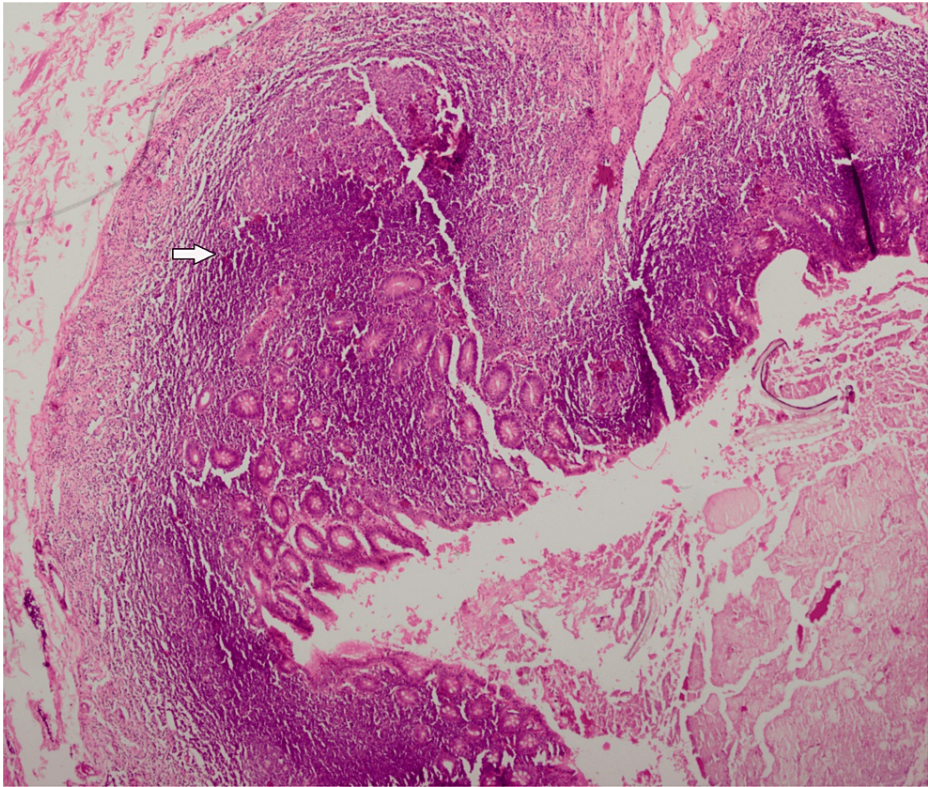

FIGURE 2: Low power view of the wall of the appendix showing acute inflammation

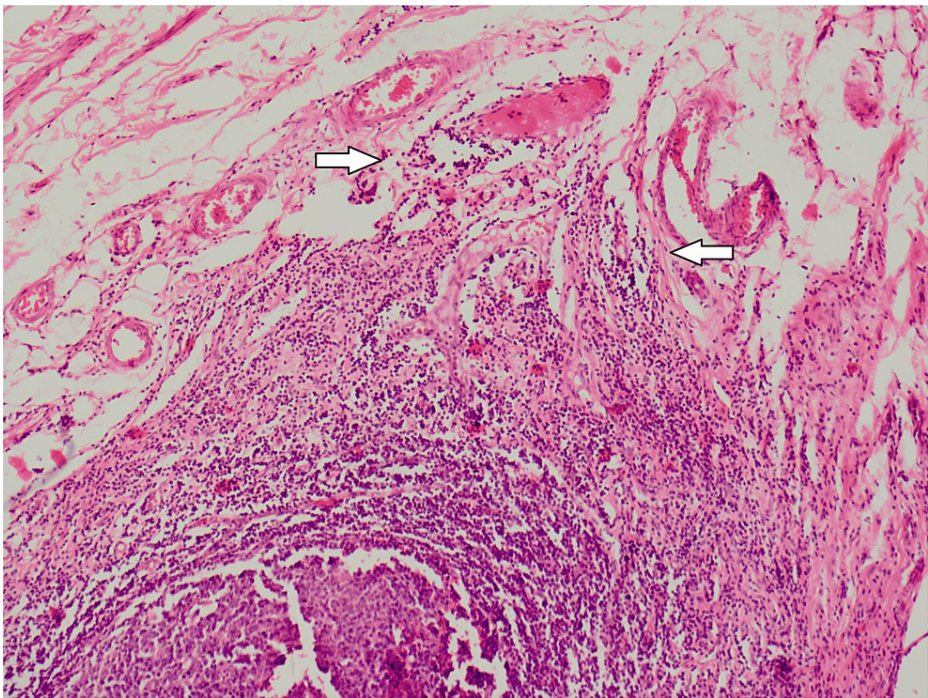

FIGURE 3: Inflammatory infiltrate in the peri-appendicular tissues, disrupting the muscular layer

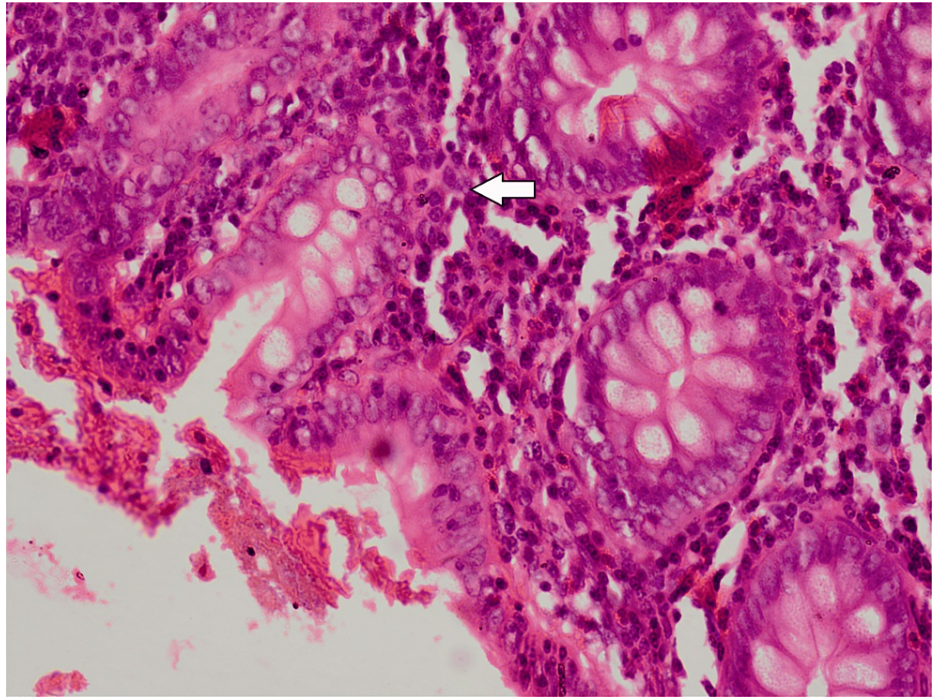

FIGURE 4: Medium power view of the appendix showing mucosal and submucosal inflammation

Discussion

The surgical complications of typhoid fever cause significant morbidity and mortality in many parts of Africa and Asia where standard medical facilities are not yet readily available [12]. The gastrointestinal manifestations of enteric fever include gastrointestinal ulcers leading to hemorrhage and perforation. Additionally, acute cholecystitis, acute pancreatitis, acute gastroenteritis, acute appendicitis, and post-infectious irritable bowel syndrome have been reported [10,13].

Acute appendicitis is one of the most common surgical emergencies and is caused by luminal obstruction of the appendix by fecolith, tumor, or submucosal lymphoid hyperplasia with superadded infection [14]. *S. typhi* can cause acute abdomen mimicking acute surgical emergencies, and it is difficult to ascertain the exact diagnosis, resulting in delayed surgical intervention and an increase in morbidity. Around 8% of cases of acute appendicitis are due to drug-sensitive *S. typhi* [15]. Cases of acute appendicitis caused by drug-sensitive *S. typhi* have been reported by Zheng et al. from China, Sartori from the USA, and Lau Susanna et al. from Hong Kong [4,15-16]. Histologically, it is similar to nonspecific appendicitis characterized by mucosal and submucosal lymphoid hyperplasia, neutrophilic infiltration, and abscess formation in the appendix [16].

We report a unique case of a young girl with type 1 diabetes mellitus and acute appendicitis caused by XDR *S. typhi*. Gastrointestinal and hepatobiliary involvement in XDR *S. typhi* infection has been reported. Abscesses in various viscera like the spleen and infarcts in the spleen and kidneys caused by XDR *S. typhi* have been reported [10-11]. Similarly, hepatic involvement manifested by more than a three-fold elevation of alanine aminotransferase in 14% of cases of XDR *S. typhi* has been reported [10]. During the course of our literature search, this is the first case of acute appendicitis caused by XDR *S. typhi*. This case would add to the emerging data on the surgical complications of XDR *S. typhi*.

Conclusions

Abdominal pain in XDR *S. typhi* infection is multifactorial. Some causes of abdominal pain like ileocolic inflammation and ulceration and mesenteric lymphadenitis settle with appropriate antibiotic therapy. But the physician should be vigilant for ileal perforation leading to peritonitis and acute appendicitis as a cause of abdominal pain that needs surgical intervention. This case highlights the importance of having a high index of suspicion for the surgical complications of XDR *S. typhi* infection. Timely intervention for these complications would reduce morbidity and mortality.

Additional Information

Disclosures

Human subjects: Consent was obtained or waived by all participants in this study. Khyber Girls Medical College, Peshawar, Pakistan issued approval 6302/Estt./KGMC. dated 25.04.2022. The institutional review board of Khyber Girls Medical College, Peshawar, Pakistan approved the reporting of the case. **Conflicts of interest:** In compliance with the ICMJE uniform disclosure form, all authors declare the following: **Payment/services info:** All authors have declared that no financial support was received from any organization for the submitted work. **Financial relationships:** All authors have declared that they have no financial relationships at present or within the previous three years with any organizations that might have an interest in the submitted work. **Other relationships:** All authors have declared that there are no other relationships or activities that could appear to have influenced the submitted work.

Acknowledgements

We acknowledge the help of Dr. Shagufta Nasir Pervez (Histopathologist), Dr. Mehreen Samad (Radiologist), Dr. Mariam Hameed (Pathologist), and Dr. Nida Babar (Resident). We also acknowledge the support of Dr. Muhammad Irfan in proofreading the manuscript.

References

1. Bhutta ZA, Salam RA, Das JK, Lassi ZS: Tackling the existing burden of infectious diseases in the developing world: existing gaps and the way forward. *Infect Dis Poverty*. 2014, 3:28. [10.1186/2049-9957-3-28](https://doi.org/10.1186/2049-9957-3-28)
2. GBD 2017 Typhoid and Paratyphoid Collaborators: The global burden of typhoid and paratyphoid fevers: a systematic analysis for the Global Burden of Disease Study 2017. *Lancet Infect Dis*. 2019, 19:369-81. [10.1016/S1473-3099\(18\)30685-6](https://doi.org/10.1016/S1473-3099(18)30685-6)
3. Khan MY, Alam SI, Khan M, Hussain F, Jan QA: Common clinical outcomes after primary closure in patients with typhoid ileal perforations: a descriptive cross sectional study in surgical department Khyber Teaching Hospital Peshawar. *Khyber J Med Sci*. 2014, 7:314-20.
4. Zheng BH, Hao WM, Lin HC, Shang GG, Liu H, Ni XJ: Salmonella typhi infection-related appendicitis: a case report. *World J Clin Cases*. 2021, 9:8782-8. [10.12998/wjcc.v9.i29.8782](https://doi.org/10.12998/wjcc.v9.i29.8782)
5. Mehrabani S: Acute appendicitis associated with typhoid fever: a case report and review of literature. *J Pediatr Rev*. 2020, 8:255-60. [10.32598/jpr.8.4.344.1](https://doi.org/10.32598/jpr.8.4.344.1)
6. Fatima M, Kumar S, Hussain M, et al.: Morbidity and mortality associated with typhoid fever among hospitalized patients in Hyderabad district, Pakistan, 2017-2018: retrospective record review. *JMIR Public Health Surveill*. 2021, 7:e27268. [10.2196/27268](https://doi.org/10.2196/27268)
7. Akram J, Khan AS, Khan HA, Gilani SA, Akram SJ, Ahmad FJ, Mehboob R: Extensively drug-resistant (XDR) typhoid: evolution, prevention, and its management. *Biomed Res Int*. 2020, 2020:6432580. [10.1155/2020/6432580](https://doi.org/10.1155/2020/6432580)
8. Hughes MJ, Birhane MG, Dorrough L, et al.: Extensively drug-resistant typhoid fever in the United States. *Open Forum Infect Dis*. 2021, 8:ofab572. [10.1093/ofid/ofab572](https://doi.org/10.1093/ofid/ofab572)
9. Ghurnee O, Ghosh AK, Abony M, et al.: Isolation of multi-drug resistant (MDR) and extensively drug resistant (XDR) Salmonella typhi from blood samples of patients attending tertiary medical centre in Dhaka city, Bangladesh. *Adv Microbiol*. 2021, 11:488-98. [10.4236/aim.2021.119036](https://doi.org/10.4236/aim.2021.119036)
10. Shahid S, Mahesar M, Ghouri N, Noreen S: A review of clinical profile, complications and antibiotic susceptibility pattern of extensively drug-resistant (XDR) Salmonella Typhi isolates in children in Karachi. *BMC Infect Dis*. 2021, 21:900. [10.1186/s12879-021-06599-2](https://doi.org/10.1186/s12879-021-06599-2)
11. Zubair CM, Haider MM, Musa MA, Khosa ZA: Challenges in the management of multiple splenic abscesses caused by extensively drug-resistant (XDR) Salmonella typhi. *J Coll Physicians Surg Pak*. 2021, 30:855-7. [10.29271/jcpsp.2021.07.855](https://doi.org/10.29271/jcpsp.2021.07.855)
12. Chalya PL, Mabula JB, Koy M, et al.: Typhoid intestinal perforations at a University teaching hospital in Northwestern Tanzania: a surgical experience of 104 cases in a resource-limited setting. *World J Emerg Surg*. 2012, 7:4. [10.1186/1749-7922-7-4](https://doi.org/10.1186/1749-7922-7-4)
13. Sonavane AD, Gupta D, Parmar T, et al.: Typhoid ulcer related massive gastrointestinal bleeding successfully treated with endoscopic therapy. *Egypt J Intern Med*. 2020, 32:1-4. [10.1186/s43162-020-00004-1](https://doi.org/10.1186/s43162-020-00004-1)
14. Bhangu A, Søreide K, Di Saverio S, Assarsson JH, Drake FT: Acute appendicitis: modern understanding of pathogenesis, diagnosis, and management. *Lancet*. 2015, 386:1278-87. [10.1016/S0140-6736\(15\)00275-5](https://doi.org/10.1016/S0140-6736(15)00275-5)
15. Sartori DJ, Sun K, Hopkins MA, Sloane MF: Typhoid fever and acute appendicitis: a rare association not yet fully formed. *Case Rep Gastroenterol*. 2017, 11:446-51. [10.1159/000479310](https://doi.org/10.1159/000479310)
16. Lau SK, Woo PC, Chan CY, Woo WL, Woo GK, Yuen KY: Typhoid fever associated with acute appendicitis caused by an H1-j strain of Salmonella enterica serotype typhi. *J Clin Microbiol*. 2005, 43:1470-2. [10.1128/JCM.43.3.1470-1472.2005](https://doi.org/10.1128/JCM.43.3.1470-1472.2005)